

Asian Journal of Research in Medical and Pharmaceutical Sciences

Volume 12, Issue 4, Page 7-15, 2023; Article no.AJRIMPS.104484 ISSN: 2457-0745

Evaluation of the Antidiabetic Potentials of *Musa acuminata* Leaves Crude Extract in Alloxan-Induced Wistar Rats

A. A. Freitas ^{a*}, L. O. Onyemeh ^b, P. O. Nneji ^c, O. M. Ola ^d and D. A. Faloye ^e

^a Department of Anatomy, Benue State University, Makurdi, Nigeria. ^b Department of Pharmacology and Therapeutic, Delta State University, Nigeria. ^c Department of Science Education, Niger Delta University, Nigeria. ^d Department of Physiology, Osun State University, Nigeria. ^e Department of Pharmacology and Drug Development, Obafemi Awolowo University, Nigeria.

Authors' contributions

This work was carried out in collaboration among all authors. All authors read and approved the final manuscript.

Article Information

DOI: 10.9734/AJRIMPS/2023/v12i4226

Open Peer Review History:

This journal follows the Advanced Open Peer Review policy. Identity of the Reviewers, Editor(s) and additional Reviewers, peer review comments, different versions of the manuscript, comments of the editors, etc are available here: <u>https://www.sdiarticle5.com/review-history/104484</u>

> Received: 11/06/2023 Accepted: 17/08/2023 Published: 26/08/2023

Original Research Article

ABSTRACT

Context: *Musa acuminata* is a plant of the tropical and subtropical regions. Over the past few decades, the health benefits of *Musa acuminata* have received much attention. All parts of the plant, including fruits, peel, pseudo stem, corm, flowers, leaves, sap, and roots, have found their use in treating many diseases in traditional medicine.

Aim: This study was conducted to appraise the protective effect of *Musa acuminata* extract on alloxan-induced Diabetics Mellitus in wistar rats.

Settings and Design: This investigation was carried out using 24 Wistar rats, both males and females. The experimental models were divided into six groups; 4 rats per group.

Asian J. Res. Med. Pharm. Sci., vol. 12, no. 4, pp. 7-15, 2023

^{*}Corresponding author: E-mail: freitasannie70@gmail.com;

Freitas et al.; Asian J. Res. Med. Pharm. Sci., vol. 12, no. 4, pp. 7-15, 2023; Article no.AJRIMPS.104484

Materials and Methods: The experimental models were divided into six groups; 4 rats per group. Alloxan was intraperitonially injected at a dose of 150 mg/kg body weight for day 1 across all groups except the positive control which is Group A together with oral administration of the aqueous extract of *Musa acuminata* (100 mg/kg, 200mg/kg and 300mg/kg body weight for the treatment group) and Group F was administered a standard drug. The animals were sacrificed on the 11th day under deep anesthesia with chloroform. The blood was collected by cardiac puncture and kidneys were collected for the histological profile.

Statistical Analysis: Kidney oxidative stress marker Malondialdehyde (MDA) and antioxidant enzyme activities Creatinine and Urea, were determined.

Results: The alloxan injection indicated an increase in Malondialdehyde (MDA), with a decrease in Urea and Creatinine when compared with the control. A remarkable decrease in antioxidant enzymes was also observed. Oxidant/antioxidant imbalance, alloxan-induced diabetic mellitus, and histological changes in the kidneys were reduced almost to normal by the administration of *Musa acuminata*.

Conclusion: Based on the current findings, *Musa acuminata* leaves at low dose (100 mg/kg body weight) in the alloxan Induced Wistar rat has some anti diabetics potential than at 200 mg/kg body weight, 300 mg/kg body weight and standard drug (Metformin).

Keywords: Alloxan; Musa acuminate; diabetics mellitus; kidney.

1. INTRODUCTION

According to Thomas D. et al., 2019, Herbal medications have been used to treat various ailments, and a vast number of the population in the world is entirely dependent on traditional medicines. 80% of the world's population relies on medicinal plants for primary health care [1]. "Herbal drugs are readily available, cheaper, time tested, and considered safer than most modern synthetic drugs. The World Health Organization (WHO) believes that the significant population of developing countries rely on traditional medicine for their primary healthcare needs" [1]. Therefore, there is an increased demand for medicinal plants in developing and developed countries.

"Musa spp (bananas) is a good source of carbohydrates, proteins, vitamins, and minerals. They contain different amino acids like threonine, tryptamine, and tryptophan, as well as flavonoid, dopamine, beta-carotene, and sterols" [2]. *Musa acuminata* is a species of banana native to Southern Asia, its range comprising the Indian Subcontinent and Southeast Asia.

"Alloxan, chemically known as 5,5-dihydroxyl pyrimidine-2,4,6-trione, is an organic compound, urea derivative, carcinogen, and cytotoxic glucose analog. Alloxan is one of the common diabetic agents often used to assess the anti diabetic potential of pure compounds and plant extracts in studies involving diabetes. Oxidative stress is the principal mechanism of many diabetic complications because of its active role in cellular injury in neuronal and vascular cells" [3]. A hyperglycemic state reduces antioxidant

levels, consequently increasing free radical production.

"Diabetics Mellitus is a health crisis in modern society and affects 537 million people worldwide. This number is expected to be increased and become the 7th leading cause of death in the world in 2030" [4]. "Diabetes is a metabolic disorder of carbohydrate, fat, and protein, affecting a large population worldwide. The management of hyperglycemia is of utmost importance to limit the severe complications of Diabetics Mellitus" [5]. The conventional treatment of Diabetics Mellitus includes insulin injections and several anti diabetic drugs such as [6], sulfonylureas metformin [7], glinides, biguanides, and acarbose [8].

"Despite the success of these drugs in lowering and regulating blood glucose levels, most of these anti diabetic drugs have adverse side effects, including gastrointestinal disorders, anemia, renal failure, weight gain, and hypoglycemia" [9]. "Therefore, searching for new natural medications with more effective and safer properties is a priority for discovering new anti diabetic drugs" [10-12].

2. MATERIALS AND METHODS

2.1 Materials

2.1.1 Acquisition of plant materials

Musa Acuminata were obtained from the modern market in Makurdi, Nigeria and was authenticated by a plant scientist in Nigeria.

2.1.2 Acquisition of alloxan

Alloxan was obtained from Unique Pharmacy and chemicals at Ibadan, manufactured by Oxford Lab Fine Chem LLP and authenticated by a University chemist in Nigeria.

2.1.3 Acquisition of metformin

Metformin was obtained from Unique Pharmacy at Ibadan, manufactured by Pharmatex industries limited and authenticated by a University chemist in Nigeria.

2.1.4 Extraction of plant materials

The preparation of plant (*Musa acuminata* leaves) was washed and sun-dried for five days. The dried leaves were ground into fine flour using a laboratory mortal and pestle, then it was sieved using a laboratory test sieve. 500mg of the sieved *Musa acuminata* leaves was dissolved in 1L of distilled water and left to stand for 48hrs after which the sample obtained was kept in a container for administration.

2.1.5 Preparation of alloxan

1.6g of alloxan was pounded using a laboratory mortar and pestle into a fine powder after which it was dissolved in 50 ml of distilled water, and diluted. The concentration of alloxan obtained was 32mg/ml.

2.1.6 Preparation of metformin

700mg of Metformin was pounded using a laboratory mortar and pestle into a fine powder after which it was dissolved in 50 ml of distilled water, and diluted. The concentration of Metformin obtained was 14mg/ml.

2.1.7 Experimental animal

Twenty-four (24) Wistar rats were purchased from Animal House. College of health science, Benue State University Makurdi, Benue, Nigeria. They were housed in the Animal House of the Department of Human Anatomy and allowed to acclimatize for one week before the commencement of the experiments. All the animals were given food (rat chow) and water ad libitum. The experiment lasted for a period of ten days during which diabetics were induced in rats in group B to E and then administration of extract started after 48h of inducements and the blood glucose level was measured using a glucometer before administration of extract in groups C to F after which experimental groups were administered aqueous extract of *Musa Acuminata* of various dosages. The experimental rats were weighed at the study's beginning and end.

2.2 Methods

2.2.1 Experimental design

A total number of 24 Wistar rats (male and female) were distributed randomly into six groups (four rats/group). The experiment lasted for ten days, during which alloxan was induced in rats in groups B to F, and after 48h of inducements and the blood glucose level was measured using a glucometer before administration of extract in groups C to F.

Group A (negative control group) received distilled water, 5mls/kg daily for ten days.

Group B (the positive control group) received 150mg/kg of alloxan intraperitonially. **Group C** received single dose of Alloxan 150mg/kg intraperitonially on day 1 and 100mg/kg of extract orally from day 3 to 10 days.

Group D received single dose of Alloxan 150mg/kg intraperitonially on day 1 and 200mg/kg of extract orally from day 3 to 10 days.

Group E received single dose of Alloxan 150mg/kg intraperitonially on day 1 and 300mg/kg of extract orally from day 3 to 10 days.

Group F received single dose of Alloxan 150mg/kg intraperitonially on day 1 and 14mg/kg of standard drug (metformin) orally from day 3 to 10 days.

2.3 Animal Sacrifice

At the end of the experiment (day 11), all the animals were humanely sacrificed. Blood was collected through the animal's left ventricle of the heart in a heparinized centrifuge tube under deep anesthesia with chloroform. The blood collected was centrifuged using a centrifuge machine at 10,000 rmp(revolution per minute) for five minutes, and the serum collected was subjected to a kidney function test (Urea and Creatinine) and estimation of oxidative stress enzymes Malondialdehyde (MDA). The kidney tissue was harvested for histological examination.

2.4 Biochemical Assay Kidney Function Test

The kidney enzymes analysis, Creatinine, and Blood Urea Nitrogen (BUN) were done using an auto-analyzer.

2.5 Estimation of Oxidative Stress Enzymes

Using the auto-analyzer, the kidney oxidative stress makers analysis was carried out for Malondialdehyde (MDA).

2.6 Data Analysis

Results obtained were analyzed using the statistical software Statistical Package for Social Scientist (SPSS version 18.0), and results were expressed as mean \pm SEM. Differences among means of the groups were determined using one-way ANOVA with LSD post hoc test. Paired sample t-test was also used as appropriate, and values were considered statistically significant when p<0.05.

3. RESULTS

3.1 Physical Observation

During administration, all the experimental animals (Wistar rats) were observed to have routine physical activity. Weight changes were observed in the experimental animals, Day 1 before administration and Day 11 after administration.

During the administration period, Table 4.1 shows body weight changes in experimental animals using one-way ANOVA. Weight changes were observed in the groups. An increase in body weights of animals was observed in Group B, C, D, E and F when compared to Group A. However, results revealed a slight decrease in the body weight of Group D compared to Group B. There was a significant increase (p<0.05) in the body weight of Group B, C, D, E and F animals compared to Group A. However, results revealed a significant increase (p<0.05) in the body weight of Group C, E and F when compared to the Group B.

3.2 Biochemical Assay

3.2.1 Kidney enzymes

3.2.1.1 Creatinine and Blood Urea Nitrogen (BUN)

Table 4.2 revealed that the Alloxan-treated group (Group B) expressed decreased levels of kidney enzymes (Creatinine and Blood Urea Nitrogen (BUN). There was a decrease in kidney enzyme (creatinine) levels in Groups B, C, D, E and F compared to Group A and an increase in Group C, D, E and F compared to Group B. However, in Urea, there was a decrease in Group B, C, D, E and F when compared to Group A and an increase in Group C, D, E and F when compared to Group B.

However, there was a significant decrease in both creatinine and Urea in Group C, D, E and F when compared to Group A.

3.3 Oxidative Stress Indicator

3.3.1Estimation of lipid peroxidation malonaldehyde

Results depicted in Table 4.3 showed that the administration of *Musa acuminata* crude extract caused a significant increase in the levels of MDA compared to the low levels observed in the control group. However, there is also a substantial difference in the decrease of MDA in Group C, D, E and F compared to the Group B.

In the liver tissue, increased levels of Malondialdehyde were recorded in Group C, D, E and F rats.

Groups	Initial body weight (g)	Final body weight (g)	Body weight difference (%)
Group A	88.70±12.44	134.82±30.88	46.12±27.30
Group B	112.50±15.90	151.84±23.26	39.34±9.13
Group C	113.10±12.81	154.08±16.90	40.98±11.94
Group D	108.30±19.17	136.04±23.99	27.74±13.93
Group E	117.70±7.54	157.18±18.23	39.48±17.31
Group F	115.65±14.65	156.98±17.45	31.33±15.86

Table 4.2. Showing the mean ± standard deviation of kidney enzymes across all groups

Groups	Creatinine (mg/dl)	Blood urea nitrogen (mg/dl)
Group A	2.02±0.08	24.12±2.87
Group B	0.77±0.19	18.36±1.52
Group C	0.91±0.27	20.56±2.06
Group D	0.99±0.53	18.81±2.51
Group E	0.97±0.26	20.81±2.59
Group F	0.95±0.37	19.87±2.34

Table 4.3. Showing the mean ± standard deviation of lipid peroxidation malonaldehyde across all groups

Groups	MDA (nmol/mg pro)
Group A	0.79±0.16
Group B	2.14±0.14
Group C	0.99±0.26
Group D	1.87±0.52
Group E	1.29±0.37
Group F	1.46±0.34

Note: *= p>0.05, extract= Musa acuminata

3.4 Histological Study of the Kidney

3.4.1 Histological observations

Microscopically the kidneys of Group A as seen in the histological test with surrounding surfaces being granular, and numerous cortical tissues were present with corticomedullary closure and devoid of vascular markings.

The photomicrograph of group A showed a normal kidney micro-structure which are: a spherical glomerulus that is composed of superficial endothelial cell capillaries, Bowman's capsules with simplified squamous cells, proximal convoluted tubules with a cuboidal cell with micro villi, distal contortus tubules with a cuboidal cell with no micro-villi, and the medulla consists of a loop of Henle with simple squamous cell.

Group B, C, D, E and F kidney sections appear contracted and have an agranular surface. The cut surface shows a general cortical tissue loss, corticomedullary differentiation, and vascular markings. Their pyramids are small but intact. The parenchyma showed much hemorrhage and vascular congestion. We also observed that there were degenerative changes in the swelling of the epithelium of the proximal.

When you compare Group B kidneys to Group A, there were varying degrees of relatively cellular

interstitial nephritis. A characteristic feature is presence of atrophic tubules, rendering a granular appearance to the kidney surface. The histomorphology of Groups C, D, E and F when compared to Group B has a near normal appearance but were not completely normal.

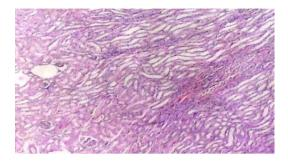

Plate 1. Served as the control group and (sterile water and feed only), Magnification= x40, using H and E

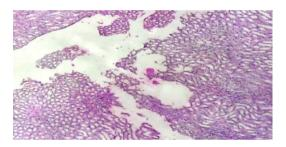

Plate 2. Served as the alloxan group (positive control), Magnification= x40, using H and E

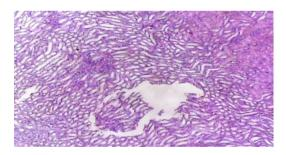

Plate 3. Served as the extract (low dose) and alloxan. Magnification= x40, using H and E

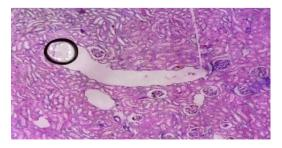

Plate 4. Served as the extract (medium dose) and alloxan. Magnification= x40, using H and E

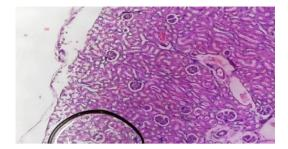

Plate 5. Served as the extract (high dose) and alloxan, Magnification = x40 using H and E

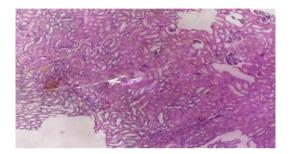

Plate 6. Served as the metformin and Alloxan, Magnification = x40 using H and E

4. DISCUSSION

Glycemic homeostasis refers to glucose balance or control within circulation in living organisms. It usually is compromised mainly in diabetes. The ability of therapeutic compounds, including medicinal plants, to restore glycemic balance or homeostasis in hyperglycemic conditions is an index of their anti diabetic function and relevance. Diabetes was induced by alloxan which aggravates the destruction of beta cells of the pancreas caused by reactive oxygen species (ROS), simulating type-1 and 2 Diabetics Mellitus [13].

4.1 Physical Observation

The present study evaluated the changes in body weight in diabetes mellitus-induced and treated animals for the entire study period. A decrease in body weight is considered a marker for developing Diabetics Mellitus. Our results indicated a considerable change in body weight between alloxan-induced and treated Wistar rats. These results agree with the findings of Miaffo D et al. [14].

Physical observation of the experimental animals (Wistar rats) revealed changes in the body weights with decrease in body weight observed in the alloxan-treated group (Group B), it could be due to the administration of alloxan. Changes in body weight have been used to indicate the adverse effects of drugs and chemicals [14].

The observed increase in Group C, D, E and F body weights suggests that the extract might be partially potent against alloxan compared to Group B's weight [15].

4.2 Kidney Enzymes

Our results showed that alloxanization caused a significant decrease in Creatinine and blood Urea nitrogen. Our results are consistent with those reported by others (Idonije B.O. et al., 2011), who showed that serum Urea and Creatinine levels were decreased in diabetics mellitus in Wistar rats. The reduced concentrations of Urea and creatinine could be due to excessive lipolysis in severe diabetes mellitus leading to ketosis and later on to acidosis in Groups B,C,D, E and F, as per the studies of Daisy and Kani, [16].

A Remarkable decrease of Creatinine and Blood Urea Nitrogen (BUN) enzyme level observed with alloxan administration in Group B animals indicates diabetic mellitus. Groups C, D, E and F shows an increase in Urea and Creatinine compared to Group B. This was ascertained by a comparative analysis of the results obtained in rats pretreated with *Musa acuminata*. Group F (Metformin) shows a decrease in Urea and Creatinine which indicates protection effect on anti diabetic.

4.3 Oxidative Stress Indicator

Malondialdehyde (MDA) dependently act in the metabolic pathways that involve free radicals. Therefore changes in antioxidant enzyme activity and oxidative stress markers MDA are indicators of Diabetics Mellitus. Extensive Malondialdehvde leads membrane disorganization to bv peroxidation of unsaturated fatty acids, which also alters the ratio of poly-unsaturated to other fatty acids. This would lead to a decrease in membrane fluidity and the death of cells. The increase in MDA is due to the toxic effect of alloxan [17].

The increased lipid Peroxidation leads to cellular infiltration and islet cell damage in Diabetics Mellitus [18]. This study noticed elevated lipid peroxidation levels in alloxan-treated Wistar rats following Omar Sekiou et al. [19] investigations. The antioxidant and free radical quenching nature of *Musa acuminata* may accomplish this normalization.

Increased antioxidant enzyme activity (MDA) observed in alloxan treated group (Group C) reflects treatment-related toxicity. This is in agreement with reports from alloxan-related toxicity studies; The increase in the level of MDA in this study toxic effect of alloxan on the kidney by Omar Sekiou et al., [19].

From the results obtained (Table 4.3), it can be concluded that the extract at a high dose (Group E) shows a high-risk case of diabetes mellitus when compared to the low dose (Group C) of the extract, as demonstrated in kidney enzyme level and oxidative stress indicators. Group F (Metformin) shows an increase in Malondialdehyde which indicates protection effect on anti diabetic but not better than Group C.

4.4 Histopathology of Treated Experimental Animals

Histological examination was used to show the severity of toxicity of alloxan-induced Diabetic mellitus. Microscopically the kidneys of Group A appeared to be expected, as seen in histological text. The surrounding surfaces were granular, and numerous cortical tissues were present with corticomedullary closure and devoid of vascular markings. Group B, C, D, E and F kidney sections appear contracted and have an agranular surface. The cut surface shows a general loss of cortical tissue, corticomedullary differentiation, and vascular markings, which agrees with the findings of Mahmoud and Mahmoud, [20], Al-Ankily et al., [21]; Elias [22], Salem et al., [23].

"The recorded alterations could describe diabetes as enhancing parenchyma destruction leading to the induction of oxidative stresses" [24]. There was coagulative necrosis (pyknosis) in the epithelium of Henle's loop and the presence of albuminous exudates in the proximal convoluted tubules. In the glomerulus, necrosis in endothelial cells caused a significant gap in the Bowman's space area, and the capsules were seen necrotic in simplex squamous cell wall structure, proximal contortus tubule, and distal contortus tubules were seen to be necrotic, simplex scaly cell wall structure was necrotic and appeared desquamated in its features. Even in the tubular sections, numerous mononuclear inflammatory cells were seen to be necrotic, following the studies of El-Ghazawy et al., [25].

When you compare Group B kidneys to Group A, there were varying degrees of relatively cellular interstitial nephritis, areas of dilated tubules alternate with atrophic tubules, rendering a granular appearance to the kidney surface, a characteristic feature [26-29]. The histomorphology of Groups C, D, E and F (especially Group C) seems to be better off than Group B, but these were not better than Group A.

5. CONCLUSION

Data from the present study indicate that the aqueous extract of *Musa acuminata* leaves at low dose (100 mg/kg body weight) in the alloxan Induced Wistar rat has some anti diabetics potential than at 200 mg/kg body weight, 300 mg/kg body weight and standard drug (Metformin). From this study, it can be concluded that the crude extract of *Musa acuminata* leaves protects against kidney oxidative damage at low dose (100mg/kg) and could be used as an effective protector against alloxan-induced diabetic mellitus.

CONSENT

It is not applicable.

ETHICAL APPROVAL

Animal Ethic committee approval has been collected and preserved by the author(s).

COMPETING INTERESTS

Authors have declared that no competing interests exist.

REFERENCES

- 1. WHO. Global center for traditional medicine in India; 2022.
- Choudhury H, Pandey M, Hua CK, et al. An update on natural compounds in the remedy of diabetes mellitus: A systematic review. Journal of Traditional and Complementary Medicine. 2018;8(3):361– 376.

DOI: 10.1016/j.jtcme.2017.08.012

3. Maiese K. New insights for oxidative stress and diabetes mellitus. Oxidative Medicine and Cellular Longevity. 2015; 875961.

DOI: 10.1155/2015/875961

4. WHO. International news room fact sheets on diabetes; 2023.

- Viigimaa M, Sachinidis A, Toumpourleka M, Koutsampasopoulos K, Alliksoo S, Titma T. Macrovascular complications of type 2 diabetes mellitus. Current Vascular Pharmacology, 2020;18(2):110–116. DOI:10.2174/15701611176661904051651 51
- Juan J, José M. Update on the treatment of type 2 diabetes mellitus. World Journal of Diabetes. 2016;7(17):354–395. DOI: 10.4239/wid.v7.i17.354
- Glossmann HH, Lutz OM. Pharmacology of metformin - an update. European Journal of Pharmacology. 2019;865: 172782.

DOI: 10.1016/j.ejphar.2019.172782

- Ma R. Acarbose: An alternative to metformin for first-line treatment in type 2 diabetes. Lancet Diabetes & Endocrinology. 2014;2(1):6–7. DOI: 10.1016/S2213-8587(13)70107-4
- Syed WG, Syed ASS, Vineetha M, Nazeerullah R, Riham ME, Hassaan AR. Effect of different antidiabetic medications on atherosclerotic cardiovascular disease (ASCVD) risk score among patients with type-2 diabetes mellitus: A multicenter non-interventional observational study; 2022.

DOI: 10.1371/journal.pone.0270143 PMCID: PMC9239438, PMID: 35763504

- Lautie E, Russo O, Ducrot P, Boutin JA. Unraveling plant natural chemical diversity for drug discovery purposes. Frontiers in Pharmacology. 2020;11:397. DOI: 10.3389/fphar.2020.00397
- 11. Dinda B, Dinda M. Natural products in obesity and diabetes: Therapeutic potential and role in prevention and treatment. Springer. Natural products, a potential source of new drug discovery to combat obesity and diabetes: Their efficacy and multi-target actions in the treatment of these diseases. 2022:101–275.
- Riaz Z, Ali MN, Qureshi Z, Mohsin M. In vitro investigation and evaluation of a novel drug based on polyherbal extract against type 2 diabetes. Journal of Diabetes Research. 2020;7357482.
 DOI: 10.1155/2020/7357482
- Ali S. Stereological and immunohistochemical study on the submandibular gland of diabetic albino rats. J. Am. Sci. 2018;14(12):24–33.
- 14. Miaffo D, Kamgue OG, Tebou NL, Temhoul CM, Kamanyi A. Antidiabetic and

antioxidant potentials of *Vitellaria paradoxa* barks in alloxan-induced diabetic rats. Clinical Phytoscience. 2019;5:44.

- Umerah NN, Asouzu AI. Evaluation of glycemic index, hypolipidemic and hypoglycemic activities of "osuune" on alloxan-induced diabetic rats; 2023. Available:https://www.sdiarticle5.com/revie w-history/99372
- Daisy P, Kani FGJ. Hypolipidemic and hepatoprotective effects of *Cassia auriculata* Linn bark extracts on streptozotocin-induced diabetics in male Wister albino rats. Asian J. Pharmaceut. Clin. Res. 2013;6(2):43–48.
- 17. Johnson UA, Eze KN, John I. Modulations in anti-oxidant activities of selected gastro-intestinal tissues in alloxaninduced, silymarin treated diabetic wistar rats. Open Journal of Gastroenterology. 2019;9(5).

DOI: 10.4236/ojgas.2019.95010

- Sekiou O, Boumendjel M, Taibi F, Boumendjel A, Messarah M. Mitigating effects of antioxidant properties of artemisia herbal alba aqueous extract on hyperlipidemia and oxidative damage in alloxan-induced diabetic rats. Arch Physiol Biochem. 2018:1–11.
- Sekiou O, Boumendjel M, Taibi F, Tichati L, Boumendjel A, Messarah M. Nephroprotective effect of artemisia herba alba aqueous extract in alloxan-induced diabetic rats. Arch Physiol Biochem. 2021:1–11.
- 20. Mahmoud E. Mahmoud M. Effect of pomegranate peel extract on submandibular salivary glands of streptozotocin-induced diabetes in rats: Histological. immunohistochemical and ultrastructural study. J. Adv. Biol. Biotechnol. 2017;13(3):1-15.
- Al-Ankily M, Shamel M, Bakr M. Epidermal growth factor improves the ultra structure of sub-mandibular salivary glands of streptozotocin-induced diabetic rats - a qualitative study. Int. J. Medi. Dental Sci. 2020;9(1):1803–1810.
- 22. Elias W. The anti-diabetic effect of hibiscus cannabinus extract on the submandibular salivary gland of alloxan-induced diabetic albino rats. Int. J. Pharmaceutical Res. Allied Sci. 2020;9(2):195–202.
- 23. Salem Z, Kamel A, AbuBakr N. Salivary exosomes as a new therapy to ameliorate diabetes mellitus and combat xerostomia and submandibular salivary gland

dysfunction in diabetic rats. J. Mol. Histol. 2021;52(3):467–477.

- 24. Sadeghinezhad J, Tootian Z, Javadi F. Anatomical and histological structure of the tongue and histochemical characteristics of the lingual salivary glands in the persian squirrel (*Sciurus anomalus*). Anat. Sci. Int. 2016;93(1):58–68.
- 25. El-Ghazawy Y, El-Zainy M, Hassan R. Histological and immunohistochemical analysis of green coffee aqueous extract effect on parotid salivary gland in streptozotocin-induced diabetic albino rats. EJH. 2020;43(3):748–762.
- 26. Das J, Parames C, Sil. Taurine ameliorates alloxan-induced diabetic renal injury, oxidative stress-related signaling pathways, and apoptosis in rats. Amino Acids. 2012;43:1509–1523.

- Idonije BO, Festus O, Oluba OM. Plasma glucose, creatinine, and urea levels in type 2 diabetic patients attending a Nigerian teaching hospital. Research Journal of Medical Sciences. 2011;5(1): 1-3.
- Muriach M, Flores-Bellver M, Romero F. J., Barcia JM. Diabetes and the brain: Oxidative stress, inflammation, and autophagy. Oxidative Medicine and Cellular Longevity. 2014:102158. DOI: 10.1155/2014/102158
- Thomas DD, Corkey BE, Istfan NW, Apovian CM. Hyperinsulinemia: An early indicator of metabolic dysfunction. Journal of the Endocrine Society. 2019;3(9):1727– 1747. DOI: 10.1210/js.2019-00065

DOI: 10.1210/JS.2019-00065

© 2023 Freitas et al.; This is an Open Access article distributed under the terms of the Creative Commons Attribution License (http://creativecommons.org/licenses/by/4.0), which permits unrestricted use, distribution, and reproduction in any medium, provided the original work is properly cited.

Peer-review history: The peer review history for this paper can be accessed here: https://www.sdiarticle5.com/review-history/104484