

Journal of Pharmaceutical Research International

33(64A): 462-470, 2021; Article no.JPRI.80858 ISSN: 2456-9119 (Past name: British Journal of Pharmaceutical Research, Past ISSN: 2231-2919, NLM ID: 101631759)

Functional and Radiological Outcome Analysis of Bipolar Prosthesis Used in Femur Neck Fracture through Inter-Prosthetic Joint Movement: A Study Protocol

Prateek Upadhyay ^{a≡*} and Ratnakar Ambade ^a

^a Department of Orthopaedics, Jawaharlal Nehru Medical College, Datta Meghe Institute of Medical Sciences, Sawangi (M), Wardha, India.

Authors' contributions

This work was carried out in collaboration between both authors. Both authors read and approved the final manuscript.

Article Information

DOI: 10.9734/JPRI/2021/v33i64A35791

Open Peer Review History: This journal follows the Advanced Open Peer Review policy. Identity of the Reviewers, Editor(s) and additional Reviewers, peer review comments, different versions of the manuscript, comments of the editors, etc are available here: <u>https://www.sdiarticle5.com/review-history/80858</u>

Study Protocol

Received 23 November 2021 Accepted 27 December 2021 Published 30 December 2021

ABSTRACT

Background: Fracture neck of femur is the commonest fracture in old aged individuals because of osteoporosis and advancing age causing more brittleness of bone. Blood to neck and head of femur is rich and complicated. A hip operation is successful only when it provide a stable hip which is pain free and has a good range of movement.

The Austin – Moore and Thompson prostheses have been used successfully for treating fracture NOF. Excruciating pain and erosion of acetabulum are very common complications after the use of the Austin- Moore prosthesis. The bipolar prosthesis was developed by James E Bateman in 1974, which had the great advantage of second joint, below the acetabulum. So hip motion is to occur at two surfaces thus reducing the articular erosion. Studies have shown that over an increasing period of time the bipolar prosthesis will become more of a unipolar prosthesis functionally due to stiffening up of the inter-prosthetic joint. By this study we will be able to assess whether bipolar prosthesis really functions as it's name suggests or vice versa.

Objectives:

1. Analysis of Inter – prosthetic joint movement in Bipolar prosthesis by radiological means.

[■]Junior Resident;

[®]Professor and Head;

^{*}Corresponding author: E-mail: prateekrpp.upadhyay@gmail.com;

2. Co-relating the inter-prosthetic joint motion with functional outcome of Bipolar prosthesis using Oxford hip score.

Methodology: By appropriate and easy sampling method, the patients undergoing Bipolar hemiarthroplasty for NOF fracture will be assessed radiologically for amount of inter-prosthetic joint motion during post-operative period.

Results: Results would be assessed on basis of clinical evaluation, functional evaluation and radiological evaluation and statistical analysis would be done to conclude the findings.

Conclusion: That over an increasing period of time the bipolar prosthesis will become more of a unipolar prosthesis functionally due to stiffening up of the inter-prosthetic joint.

Keywords: Radiograph; X-ray; bipolar; hip hemiarthroplasty; fracture neck of femur; inter-prosthetic joint movements.

1. INTRODUCTION

Fracture neck of femur is a common orthopaedic problem in old age and they have a tremendous impact on both the health care system and society in general [1]. The NOF fracture remains an unsolved fracture in terms of treatment inspite of better implant design, surgical technique and patient care [2]. NOF fractures are on the rise, which is not surprising given that overall life expectancy has increased significantly over the last few decades. These fractures may double in the next 20 years, and the fracture rate has increased to twice for each decade of life after the fifth [3]. Because of osteoporosis and advancing age, which causes bone brittleness, this is the most common fracture in the elderly. As a result, prolonged immobilisation during such fractures in the elderly will jeopardise the patients' lives. The blood flow to the neck and head of the femur is rich and complicated. A good blood supply is vital for better healing process [4]. The main consequences of this fracture include non-union, avascular necrosis of the femoral head, and secondary degenerative arthritis. Non-union may be under the surgeon's control, while avascular necrosis and arthritis may be beyond his control. This complicates the management of these fractures because the healing process is never certain. It's also common knowledge that the hip is a weightbearing joint that is responsible for a variety of performance-related functions. A good hip joint procedure should result in a pain-free, stable hip with a wide range of motion.

Since the early 1950s, prosthetic replacement has been used to solve problems such as femoral neck fracture necks and vitallium intramedullary prosthesis, which has helped to prevent non-union and avascular necrosis. This prosthesis was proven to be extremely useful, with promising results. The Austin – Moore and Thompson prostheses have been used

treating NOF. successfully for fracture Excruciating pain and erosion of acetabulum are very common complications after the use of the Austin- Moore prosthesis [5,6]. The bipolar prosthesis was developed by James E Bateman in 1974, which had the great advantage of second joint, below the acetabulum. So hip motion is to occur at two surfaces thus reducing the articular erosion [7]. However, studies that attempted to demonstrate the relative movements at the interfaces produced contradictory results. It is well known that friction particulate debris from generates the polyethylene liner, which was thought to be the cause of foreign body reaction, resulting in stiffening of the interprosthetic joint as well as osteolysis and aseptic loosening of the implant [8]. According to studies, the stiffening of the inter-prosthetic joint causes the bipolar prosthesis to function more like a unipolar prosthesis over time [9]. This research presents the assessment of the IPJ movement in bipolar prosthesis done for fracture NOF at 6 months and mid-term follow-up by radiological means [10]. By this study we will be able to assess whether bipolar prosthesis really functions as it's name suggests or vice versa as the literature suggests.

Aim and Objectives:

Aim:

Analysis of the inter-prosthetic joint movement in bipolar hemi-arthroplasty done for NOF fracture patient through X-rays.

Objectives:

- 1. Analysis of Inter prosthetic joint movement in Bipolar prosthesis by radiological means.
- 2. Co-relating the inter-prosthetic joint motion with functional outcome of Bipolar prosthesis using Oxford hip score

2. MATERIALS AND METHODS

Study Design:

- 1. Prospective study
- 2. Retrospective study

Source of data:

Consist of 2 parts.

Part I is a (prospective study) in which Patient's who would undergo Bipolar hemiarthroplasty for NOF fracture at AVBRH will be included in the study after obtaining their consent during the period of May 2019 to April 2021. Study will be done on a total of 50 patients.

Part II will be a retrospective study where we take a data of patients who were operated earlier in our institute and had completed at least 2 years of follow-up.

Methodology:

By appropriate and easy sampling method, the patients undergoing Bipolar hemiarthroplasty for NOF fracture will be assessed radiologically for amount of inter-prosthetic joint motion during post-operative period.

Inclusion Criteria:

Patients who underwent bipolar hemiarthroplasty for NOF fracture would be included from 2016 onwards.

Exclusion Criteria:

- Bedridden patients
- Patients who have had post-operative infection,
- Patients who have developed myositis following bipolar hemiarthroplasty and
- Patients who have had Peri-prosthetic fractures

Implant used:

For all patients Life ortho care Bipolar prosthesis will be used (ISO – 13485 certified company). The implant is constructed of stainless steel 316. The femoral stem measures 150 mm in length and 8 mm in diameter. The diameter of the outer head ranges from 37 to 53 mm, with 2 mm increments. The inner diameter of the prosthetic femoral head was 26 mm, and the lining between the outer and inner heads was

constructed of UHMWPE (Ultra High molecular Weight Polyethtylene). The angle of the neck shaft is 130 degrees. There are two forms of prosthesis (Fixed solely with collar, Modular with or without collar, and Extra – extended stem).

Part 1 - (Prospective study):

Pre-operative management: All patients who are undergoing bipolar hemiarthroplasty for fracture neck of femur will be considered for the study after getting a written consent from them.

All Patients will be adequately worked up before surgery. A detailed history about the mode of injury and type of fracture will be noted.

Surgical Procedure: Surgeries would be elective and done with all the aseptic precautions, Surgery will be performed under spinal anaesthesia or GA. Patient would be positioned laterally lying on the unaffected side. For all the patients Modified posterolateral approach will be used in our series.

Post-operative protocol: Abduction and external rotation of the limb would be avoided as much as possible throughout the post-operative period. During the immediate post-operative patients phase, all will receive Quads strengthening exercises as well as mechanical DVT prophylaxis. All patients will begin full weight bearing ambulation as soon as they are able. Specific X-rays would be taken after the initial pain subsided to assess the inter-prosthetic joint (IPJ) and outer bearing movement during the immediate post-op period (24 to 48 hours), at 6 weeks, and after 6 months with the operated hip in neutral and maximum abducted positions.

X-ray Technique:

Two A.P X-rays of pelvis will be taken.

1. Limbs in neutral position and neutral rotation X-ray with affected limb in Maximum abduction will be taken.

Radiological Assessment:

We follow the method of plain radiographs, as described by Bochner.

On the X-ray in the neutral position, 3 lines are drawn as follows:

Line 1: A tangent is drawn through the inferior aspects of bith the ischial tuberosities which is used as a reference line.

Line 2: A tangent drawn along the Inferior aspect of acetabular part of the prosthesis.

Line 3: Line along the centre of femoral stem's long axis.

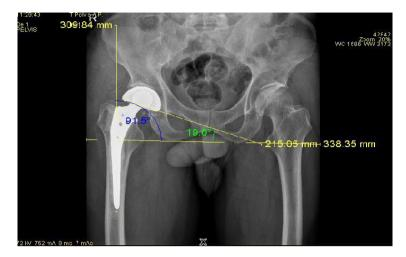

Fig. 1. X-ray image

Angle A is defined as the intersection of the line 1 and line 2

Angle B is formed by the intersection of the line 2 and line 3

The same process will be repeated on the maximum abduction AP X-ray also and angles are marked as A1 and B1.

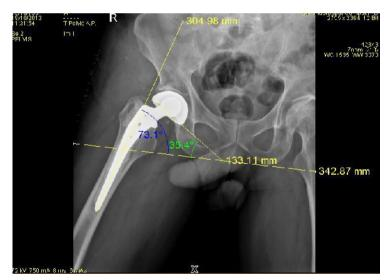

Fig. 2. X-ray of pelvis

Now, B2 is the difference b/w angle B and B1 which represents total amount of abduction of the hip in the operated limb.

A2 is the difference b/w angle A and A1 which represents the extent of motion taking place between the acetabular part and the acetabulum (Outer bearing interface).

As we have 2 variables ie. (B2 - total amount of abduction, A2 - motion at the outer bearing interface), the difference between B2 and A2 represents the extent of abduction happening at the Inter- Prosthetic joint.

Thus the sum of abduction, movement at outer bearing interface and Movement at inter-prosthetic joint will be calculated and tabulated for each patient at each follow-up.

Example:

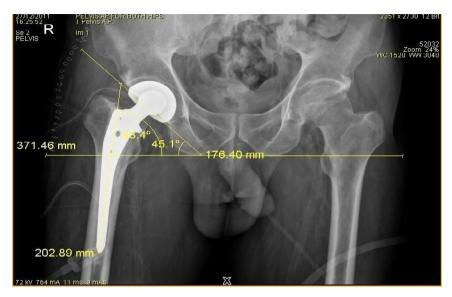

Fig. 3. X-ray of pelvis with both hips (neutral position) with Bipolar prosthesis on right side showing Angle A – 45.1 and Angle B – 86.4 degrees

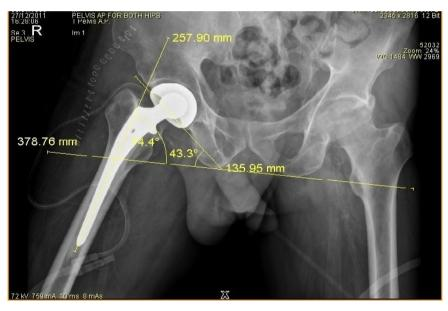

Fig. 4. X-ray of pelvis with both hips (Abduction of operated hip) with Bipolar prosthesis on right side showing Angle A1 – 43.3 and Angle B1 – 74.4 degrees

A = 45.1, B = 83.4, A1 = 43.3, B1 = 74.4 (DEGREES)

B2= 9 DEGREES (TOTAL ABDUCTION)

A2 = 1.8DEGREES (MOTION @ OUTER CUP)

B2-A2 = 7.2 DEGREES (INTER-PROSTHETIC JOINT MOTION)

A2 = 20 % (MOTION @ OUTER CUP)

B2 - A2 = 80 % (INTER-PROSTHETIC JOINT MOTION)

After the half yearly follow-up, in addition to Radiological assessment Functional outcome will also be assessed with Oxford hip score.

Part – 2 (Retrospective study):

Patients in this group who have already undergone Bipolar H.A and completed 2 years follow-up will be received. The x-rays will be taken in the similar fashion as described above.

Functional outcome assessment will be done using Oxford hip score. The retrospective study helps us to assess Inter prosthetic joint movement at 6 months follow-up.

Oxford Hip Score (OHS):

• It's useful to Analyse the results post surgical procedures by measuring patient's perceptions in relation to surgery. OHS assesses pain (6 items) and function (6 items) of the hip in relation to daily activities such as walking, dressing, sleeping etc.12 items with 5 categories of responses. Scores range from 0 to 4 (worst to best).

Grading:

0 to 19 Worst, indicates extreme hip arthritis, requires some form of surgical intervention.

20 to 29 Fair, indicates moderate to severe hip arthritis. Assessment by X-ray.

30 to 39 Good, indicates mild to moderate hip arthritis.

40 to 48 Excellent, indicates satisfactory joint function. requires no formal treatment.

Statistical Analysis - Appropriate statistical test would be applied to analyze data.

Follow-up:

Follow-up of all patients at 2 weeks, 6 weeks, 3 months and 6 months.

3. RESULTS

Results would be assessed on basis of clinical evaluation, functional evaluation and radiological evaluation and statistical analysis would be done to conclude the findings.

4. DISCUSSION AND CONCLUSION

The primary benefit of the Bipolar prosthesis over a conventional unipolar prosthesis is mobility at the two interfaces, namely between the

prosthetic inner femoral head and the polvethylene liner and between the acetabulum and the outer head. This study hypothesised that by minimising wear caused by sliding motion in the acetabular socket, issues such as acetabular erosions could be delayed or averted. The prosthesis has been scanned in various nonweight-bearing and static weight-bearing positions to quantify the fraction of movement that occurs at the inter-prosthetic joint in a bipolar prosthesis in several radiography examinations. According to Drinker and Murray, while some inner motion occurred in most implants, it was less than predicted. Philips TW (1987) had done a study on Fluroscopic movement in 100 patients undergone Bateman who had Bipolar arthroplasty. Out of these 100 patients Group I had 76 patients with arthritis of hip and Group II had 24 patients with neck of femur fractures. In 80% of group I patients, the prosthesis retained Bipolar function at the end of 4 years follow-up study as compared to only 25% of group II patients retained the bipolar functioning of the prosthesis.

Verbene G.H.M (1983), did a radiological study of movements of two components in Variokopf prosthesis in 20 patients with fracture neck of femur during Immediate, 1 month and 3 months post-operative period. He observed that the IPJ lost mobility and at 3 months it became almost completely stiff with inter-prosthetic joint motion of only 16.9% being retained.

Presence of systemic disorders like hypertension [11-17], diabetes [18-23] also play a key role in fracture healing and treatment of these underlying entities needs to be addressed properly. Few of the other related studies on bone and joint disorders are available [24-38].

CONSENT

As per international standard or university standard, patients' written consent will be collected and preserved by the author(s).

ETHICAL APPROVAL

As per international standard or university standard written ethical approval will be collected and preserved by the author(s).

COMPETING INTERESTS

Authors have declared that no competing interests exist.

REFERENCES

- 1. Arvind Kumar SM, Kumar NV, Udayamoorthy S. Radiological assessment of inter-prosthetic joint movement in bipolar hip hemiarthroplasty for fracture neck of femur. International Journal of Orthopaedics. 2017;3(2):583-9.
- Arvind Kumar SM, Kumar NV, Udayamoorthy S. Radiological assessment of inter-prosthetic joint movement in bipolar hip hemiarthroplasty for fracture neck of femur. International Journal of Orthopaedics. 2017;3(2):583-9.
- Wirth MA, Rockwood CA. Acute and chronic traumatic injuries of the sternoclavicular joint. JAAOS-Journal of the American Academy of Orthopaedic Surgeons. 1996;4(5):268-78.
- 4. Chandler SB, Kreuscher PH. A study of the blood supply of the ligamentum teres and its relation to the circulation of the head of the femur. JBJS. 1932;14(4):834-46.
- Johnston CE, Ripley LP, Bray CB, Shaffer LW, Strong TE, Henning GD, Pruner RA. Primary endoprosthetic replacement for acute femoral neck fractures: a review of 150 cases. Clinical Orthopaedics and Related Research[®]. 1982;167:123-30.
- 6. Moore AT. Discussion on femoral head prosthesis. JBJS1965 A. 1965;47.
- 7. Bateman JE. Single assembly total hip arthroplasty, preliminary report. Orthop Digest. 1974;15:35-43.
- Cordasso P. Evolution of treatment of femoral neck fractures. Arch Surg. 1972; 37:871.
- 9. Carnesale PG, Anderson LD. Primary prosthetic replacement for femoral neck fractures. Archives of Surgery. 1975; 110(1):27-9.
- 10. Badgley C. Treatment of displaced subcapital fractures of the femoral neck in aged with immediate replacement arthroplasty (Discussion). JBJS. 1961;43: 606.
- 11. Papalkar P, Kumar S, Agrawal S, Raisinghani N, Marfani G, Mishra A. Heterotaxy syndrome presenting as severe pulmonary artery hypertension in a young old female: case report. Journal of Gerontology and Geriatrics. 2018;66(2): 59–61.
- 12. Charan N, Choudhari M, Sonkusale M, Deshpande R. Anesthetic management of chronic thromboembolic pulmonary

hypertension for pulmonary endarterectomy. Journal of Datta Meghe Institute of Medical Sciences University. 2017;12(4):289–91.

Available:https://doi.org/10.4103/jdmimsu.j dmimsu_40_17

13. Gaikwad KB, Joshi NG, Selkar SP. Study of nitrosative stress in 'pregnancy induced hypertension. Journal of Clinical and Diagnostic Research. 2017;11(3): BC06–8.

Available:https://doi.org/10.7860/JCDR/20 17/23960.9396.

 Yadav S, Agrawal M, Hariharan C, Dewani D, Vadera K, Krishna N. A comparative study of serum lipid profile of women with preeclampsia and normotensive pregnancy. Journal of Datta Meghe Institute of Medical Sciences University. 2018;13(2):83–86. Available:https://doi.org/10.4103/idmimsu.j

Available:https://doi.org/10.4103/jdmimsu.j dmimsu_70_17

- Kumar S, Bhayani P, Hathi D, Bhagwati J. Hyponatremia initial presenting feature of normal pressure hydrocephalus in elderly patient: a rare case report. Journal of Gerontology and Geriatrics. 2018;66(3): 156–57.
- 16. Bhinder HHPS, Kamble TK. The study of intima-media thickness carotid in prediabetes and its correlation with cardiovascular risk factors. Journal of Datta Meghe Institute of Medical Sciences University. 2018;13(2):79-82. Available:https://doi.org/10.4103/jdmimsu.j dmimsu_58_18.
- Khatib MN, Kirubakaran R, Gaidhane S, Shankar AH, Quazi Syed Z. Yoga for improving functional capacity, quality of life and cardiovascular outcomes in people with heart failure. Cochrane Database of Systematic Reviews. 2017;7. Available:https://doi.org/10.1002/14651858 .CD012015.pub2.
- Cladius S, Jadhav U, Ghewade B, Ali S, Dhamgaye T. Study of diabetes mellitus in association with tuberculosis. Journal of Datta Meghe Institute of Medical Sciences University. 2017;12(2):143–47. Available:https://doi.org/10.4103/jdmimsu.j dmimsu_62_17.
- 19. Bhinder HHPS, Kamble TK. The study of carotid intima-media thickness in prediabetes and its correlation with cardiovascular risk factors. Journal of Datta Meghe Institute of Medical Sciences University. 2018;13(2):79–82.

Available:https://doi.org/10.4103/idmimsu.i dmimsu 58 18.

Rathi N, Taksande B, Kumar S. Nerve 20. conduction studies of peripheral motor and sensory nerves in the subjects with prediabetes. Journal of Endocrinology and Metabolism. 2019;9(5):147-50.

Available:https://doi.org/10.14740/jem602.

21. Walinjkar RS, Khadse S, Kumar S, Bawankule S, Acharya S. Platelet indices as а predictor of microvascular complications in type 2 diabetes. Indian Journal of Endocrinology and Metabolism. 2019;23(2):206-10.

Available:https://doi.org/10.4103/ijem.IJEM -13-19.

Phadnis P, Kamble MA, Daigavane S, 22. Tidke P, Gautam S. Prevalence and risk hemoglobin A1c, factors serum magnesium, lipids, and microalbuminuria for diabetic retinopathy: A rural hospitalbased study. Journal of Datta Meghe Institute of Medical Sciences University. 2017;12(2):121-32. Available:https://doi.org/10.4103/idmimsu.i

dmimsu 59 17.

Dande R, Gadbail AR, Sarode S, Gadbail 23. MPM, Gondivkar SM, Gawande M, Sarode Sarode Patil SC, GS, S. Oral manifestations in diabetic and nondiabetic chronic renal failure patients receiving hemodialysis. Journal of Contemporary Dental Practice. 2018;19(4):398-403.

Available:https://doi.org/10.5005/jpjournals-10024-2273.

Mundada G, Khan S, Singhania S, Gupta 24. V, Singh P, Khan S. Type-I monteggia with ipsilateral fracture of distal radius epiphyseal injury: A rare case report. Annals of African Medicine. 2017;16(1): 30-32.

Available:https://doi.org/10.4103/aam.aam 55 16.

Belekar V. A comparative study to evaluate 25. the efficacy of butorphanol as an adjuvant to epidural analgesia for rib fractures. Journal of Datta Meghe Institute of Medical Sciences University. 2017;12(3): 166-69. Available:https://doi.org/10.4103/jdmimsu.j

dmimsu 105 17

26. James SL, Castle CD, Dingels ZV, Fox JT, Hamilton EB, Liu Z, Roberts NL, Sylte DO, Bertolacci GJ, Cunningham M, Henry NJ. Estimating global injuries morbidity and mortality: Methods and data used in the Global Burden of Disease 2017 study. Injury Prevention. 2020;26(Suppl 2):i125-53.

- 27. Pradhan S, Madke B, Kabra P, Singh AL. Anti-inflammatory and immunomodulatory effects of antibiotics and their use in Journal dermatology. Indian of dermatology. 2016;61(5):469.
- Acharya S, Shukla S, Mahajan SN, Diwan 28. dengue myositis SK. Acute with rhabdomyolysis and acute renal failure. Annals of Indian Academy of Neurology. 2010;13(3):221.
- 29. Gadbail AR, Chaudhary M, Patil S, Gawande M. Actual Proliferating Index and p53 protein expression as prognostic marker in odontogenic cysts. Oral Diseases. 2009;15(7):490-8.
- Prasad N, Bhatt M, Agarwal SK, Kohli HS, 30. Gopalakrishnan N, Fernando E, Sahay M, Rajapurkar M, Chowdhary AR, Rathi M, Jeloka T. The adverse effect of COVID pandemic on the care of patients with kidnev diseases in India. Kidnev International Reports. 2020;5(9):1545-50.
- 31. Walia IS, Borle RM, Mehendiratta D, Yadav AO. Microbiology and antibiotic sensitivity of head and neck space infections of odontogenic origin. Journal of Maxillofacial and Oral Surgery. 2014; 13(1):16-21.
- Lohe VK, Degwekar SS, Bhowate RR, 32. Kadu RP, Dangore SB. Evaluation of correlation of serum lipid profile in patients with oral cancer and precancer and its association with tobacco abuse. Journal of Pathology Medicine. Oral & 2010;39(2):141-8.
- 33. Korde S, Sridharan G, Gadbail A, Poornima V. Nitric oxide and oral cancer: A review. Oral Oncology. 2012;48(6):475-83.
- Gondivkar SM. Gadbail AR. Gorham-Stout 34. syndrome: A rare clinical entity and review of literature. Oral Surgery, Oral Medicine, Oral Pathology, Oral Radiology, and Endodontology. 2010;109(2):e41-8.
- Gadbail AR, Chaudhary M, Gawande M, 35. Hande A, Sarode S, Tekade SA, Korde S, Zade P, Bhowate R, Borle R, Patil S. Oral squamous cell carcinoma in the background of oral submucous fibrosis is a distinct clinicopathological entity with better prognosis. Journal of Oral Pathology & Medicine. 2017;46(6):448-53.
- Gadre PK, Ramanojam S, Patankar A, 36. Gadre KS. Nonvascularized bone grafting

for mandibular reconstruction: myth or reality?. Journal of Craniofacial Surgery. 2011;22(5):1727-35.

 Sorte K, Sune P, Bhake A, Shivkumar VB, Gangane N, Basak A. Quantitative assessment of DNA damage directly in lens epithelial cells from senile cataract patients. Molecular Vision. 2011;17:1.

 Basak S, Rajurkar MN, Mallick SK. Detection of Blastocystis hominis: a controversial human pathogen. Parasitology Research. 2014;113(1):261-5.

© 2021 Upadhyay and Ambade; This is an Open Access article distributed under the terms of the Creative Commons Attribution License (http://creativecommons.org/licenses/by/4.0), which permits unrestricted use, distribution, and reproduction in any medium, provided the original work is properly cited.

> Peer-review history: The peer review history for this paper can be accessed here: https://www.sdiarticle5.com/review-history/80858